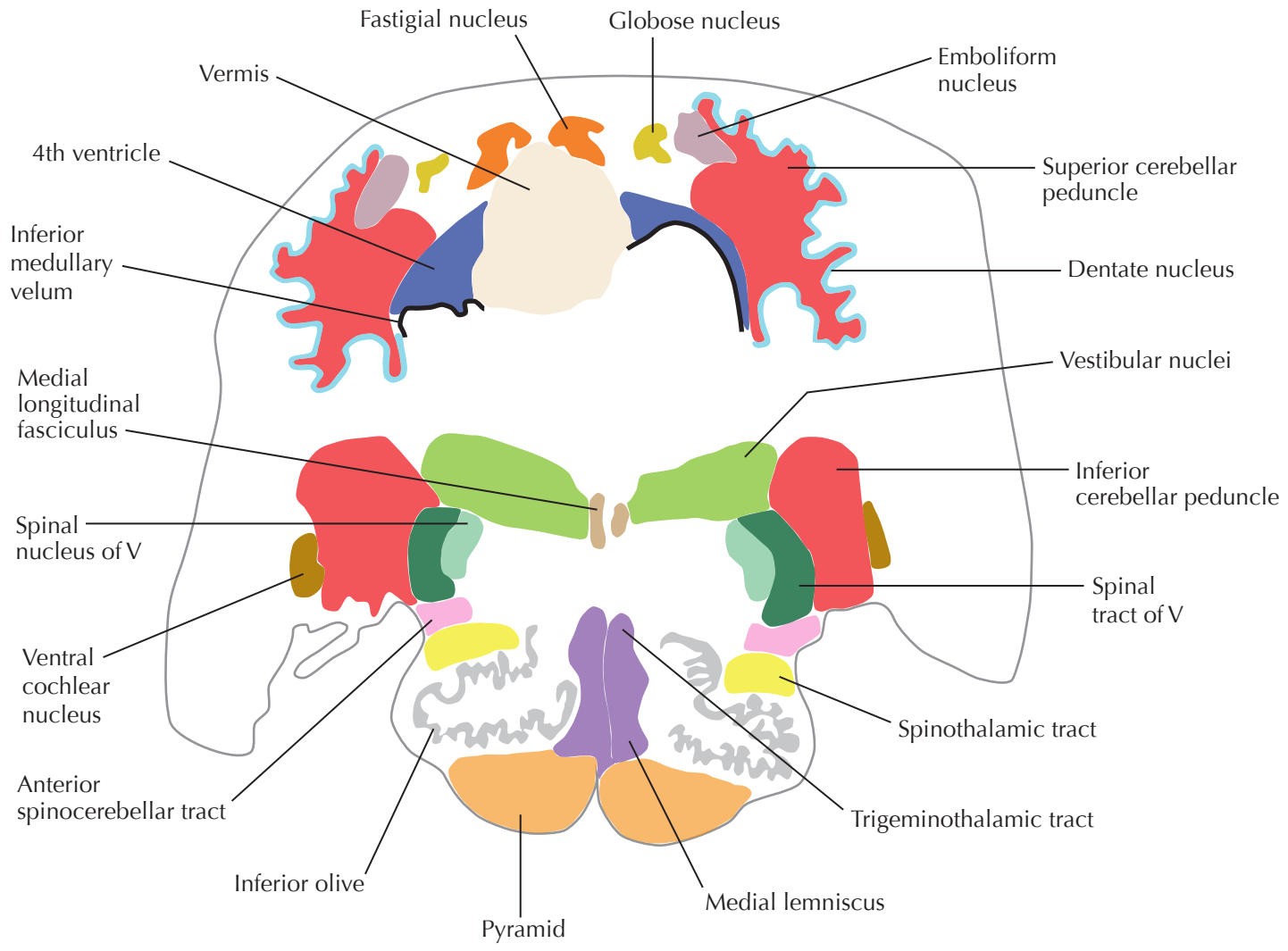
Fastigial nucleus
Globose nucleus
Vermis
Emboliform nucleus
4th ventricle
Superior cerebellar peduncle
Inferior medullary velum
Dentate nucleus
Vestibular nuclei
Medial longitudinal fasciculus
Inferior cerebellar peduncle
Spinal nucleus of V
Spinal tract of V
Ventral cochlear nucleus
Spinothalamic tract
Anterior spinocerebellar tract
Trigeminothalamic tract
Inferior olive
Medial lemniscus
Pyramid